



Ser: 4/Img: 10
Loc: -53.1 mm
542 /1084

A
HFS

Bonner General Hospital MRI
SWENSON, MICHAEL
122671
4/14/06 17:55:54

**GIANT
PANDA
FACE AND
EMERGING
CUB**

R

L

256 x 256/2 NEX
TR 6350/TE 99/Flip Angle 90
Thk 5 mm/FOV 24 cm
18:05:55
10/23 AX T2 FSE S TR=6350 TE=99.712



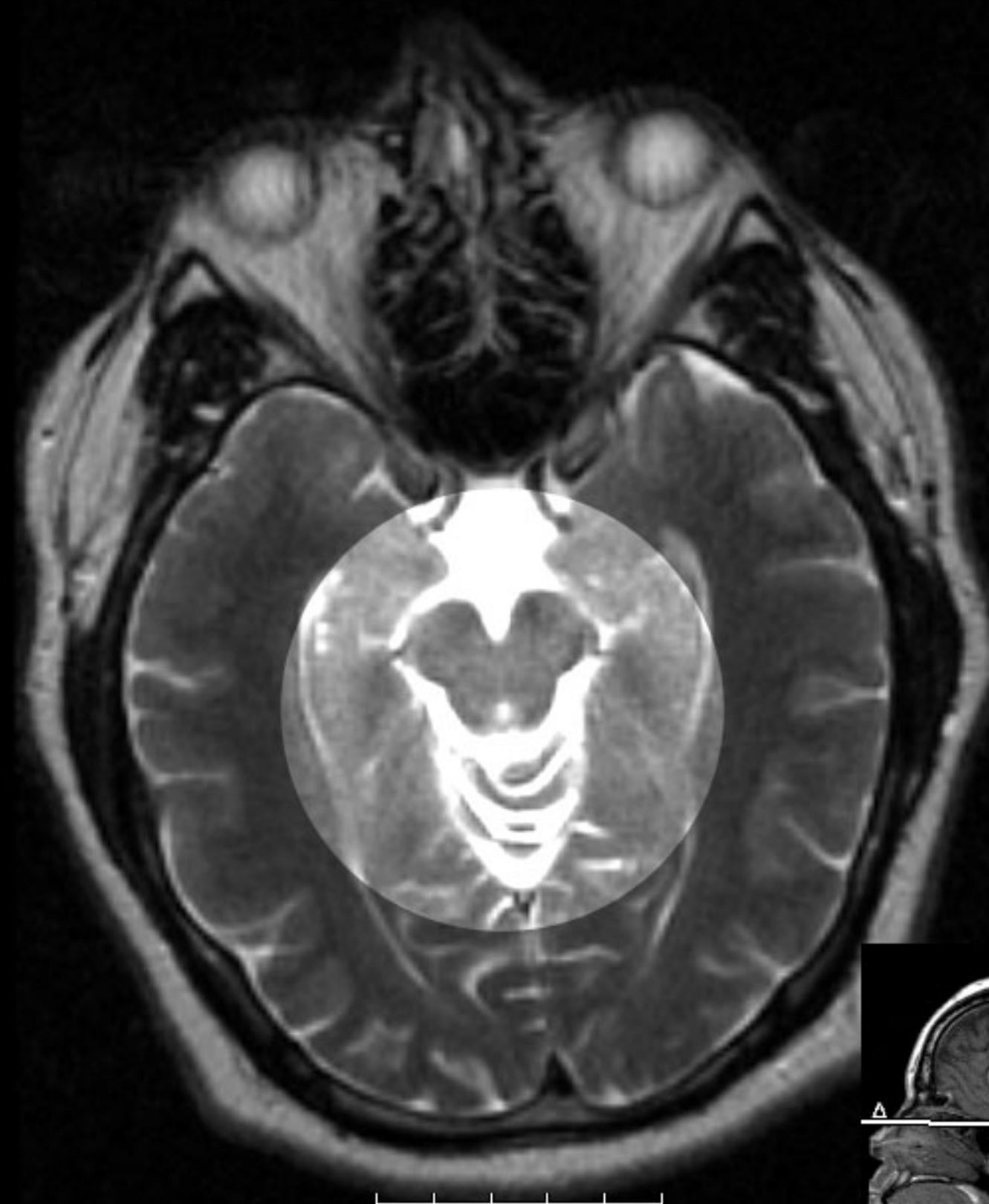

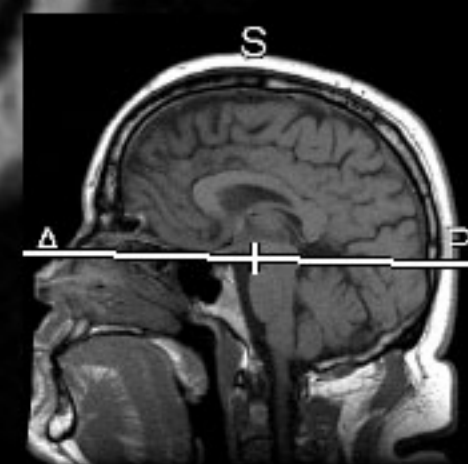

2.7x



Ser: 4/Img: 9
Loc: -59.6 mm
545 /1090

Bonner General Hospital MRI
SWENSON, MICHAEL
122671
4/14/06 17:55:54

**GIANT
PANDA
FACE
UNDIAGNOSED
WILSONS
DISEASE**

A
HFS

Avg=411.50, Std=191.14,
Area=20.25 sq cm
Not Hounsfield or OD Units!

256 x 256/2 NEX
TR 6350/TE 99/Flip Angle 90
Thk 5 mm/FOV 24 cm
18:05:55
9/23 AX T2 FSE S TR=6350 TE=99.712



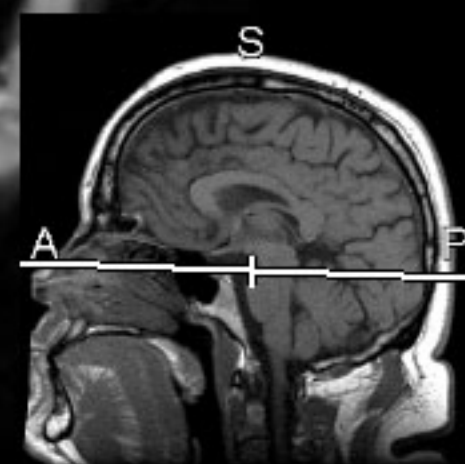

2.7x